



## Lesion interpretation

Recognizing coronary pathology

---

---

---

---



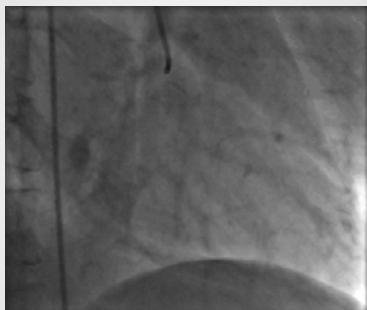

---

---

---

---

---

---

---

---



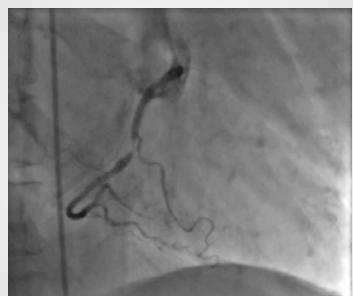

---

---

---

---

---

---

---

---



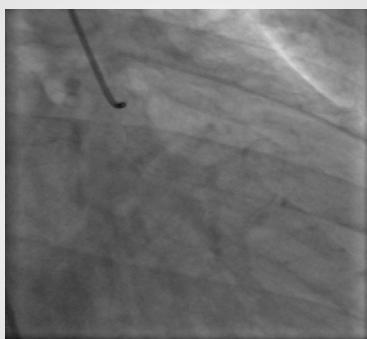

---

---

---

---

---

---

---

---

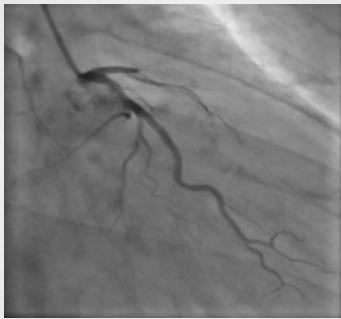

---

---

---

---



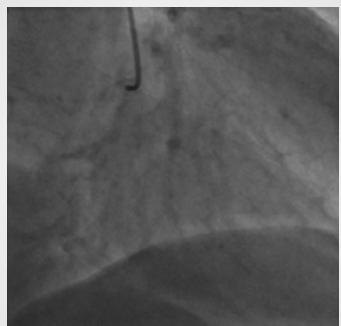

---

---

---

---

---

---

---

---



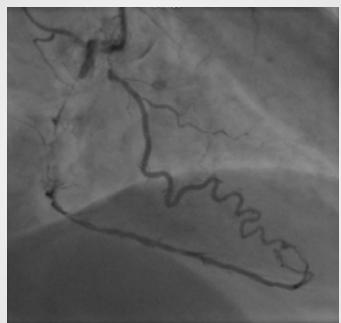

---

---

---

---

---

---

---

---



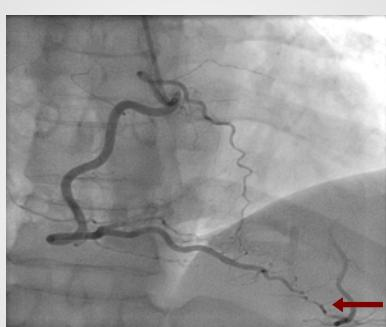

---

---

---

---

---

---

---

---